

ORIGINAL ARTICLE

Gastroduodenal tuberculosis- a report of three cases and review of literature

Puneet Dargan .Shandip Kumar Sinha.Nain Singh.B. K. Jain.U.K.Shrivastava

ABSTRACT

Gastroduodenal tuberculosis is a rare clinical entity. Lack of specific clinical, radiological and endoscopic features makes diagnosis difficult. We report our experience of three cases of gastroduodenal tuberculosis presenting with proximal intestinal obstruction and review the available literature.

Key words: Gastroduodenal tuberculosis, gastric outlet obstruction

Introduction

Gastroduodenal tuberculosis is rare¹. Lack of specific clinical, radiological & endoscopic features makes diagnosis difficult. We report three cases of gastroduodenal tuberculosis in immunocompetent patients without any evidence of pulmonary involvement.

CASE REPORT

Case-1

A 40 years old male presented with complaints of vomiting for 6 months, epigastric pain for 3 months and with significant weight loss. Clinical examination revealed epigastric fullness with succussion splash. No lump was palpable in abdomen. X ray chest, complete hemogram, and renal function tests were within normal limits. Liver function test showed raised total bilirubin of 3 mg/dl and serum alkaline phosphatase of 384 IU/dl. Upper GI endoscopy showed deformed and narrowed antrum, with non passage of scope in duodenum with dilated stomach. Abdominal CT scan revealed upper GI obstruction at level of 2nd part of duodenum. There was IHBRD with dilatation of common bile duct up to distal end with ill defined pancreatic mass. A diagnosis of carcinoma head of pancreas was made. Per operatively, the pancreas was normal with no evidence of any mass lesion. The second part of duodenum was stenosed and indurated. There were peri choledochal

lymph nodes causing obstruction and dilatation of common bile duct (fig.1). A diagnosis of duodenal carcinoma was made in view of operative findings. A Roux-en-y choledochojejunostomy with posterior Gastrojejunostomy and truncal vagotomy was performed. Lymph nodes were sampled for histopathological examination. Histopathology of the lymph node revealed caseating granuloma. He was put on Anti tubercular treatment and has now recovered.

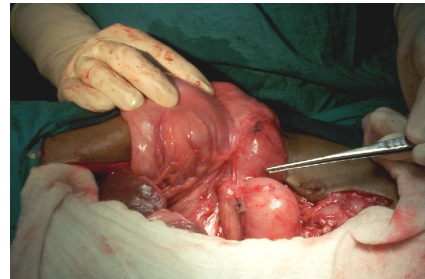

Fig 1

Case-2

A 20-year-girl presented with a history suggestive of proximal gastrointestinal tract obstruction of three months duration. Clinical examination showed scaphoid abdomen. Biochemical examinations were within normal limit. Upper GI endoscopy showed dilated stomach and duodenum. CECT showed obstruction at 3rd part of duodenum and a provisional diagnosis of superior mesenteric artery syndrome was made (fig2). Laparotomy showed stricture and tubercles in 3rd part and 4th part of duodenum. Retrocolic posterior gastrojejunostomy was performed. Histopathology showed caseating granuloma. Postoperatively patient was put on anti tubercular treatment.



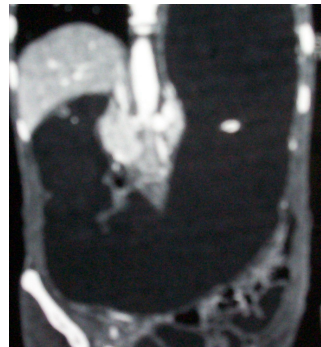

Fig 2

Address for correspondence and reprints:

Dr. Puneet Dargan
B 2/532; Ekta gardens
I.P. extension
Delhi-92
Phone no.-01122722963
E. Mail address-puneetdargan@yahoo.com

Case- 3

A 22-years-male presented with pain right upper abdomen with vomiting of undigested food residue for last 2 months. Pain was precipitated by meals. There was no history of hematemesis, melena or any systemic illness. Clinical examination was within normal limits. Upper GI endoscopy showed gastric residue with edematous mucosal folds in duodenum. Scope could not be negotiated further. Biopsy from the duodenal mucosa showed epithelioid cell granuloma. His ESR was 28 mm/ 1st hr. Ultrasound abdomen and chest X-ray was normal. Mantoux test was negative and gastric aspirate were negative for acid fast bacilli. Barium Meal showed a long segment stricture of the first part of duodenum. Tubercular etiology was strongly suspected. Laparotomy showed enlarged, hypertrophied stomach with multiple caseating lymph nodes. Anterior gastrojejunostomy with truncal vagotomy was done and lymph nodes were taken for histopathological examination. Histopathology showed tubercular lymphadenitis. The patient was put on anti-tubercular therapy.

DISCUSSION

Gastroduodenal tuberculosis is uncommon with a reported incidence of 0.003% to 0.21% of all routine autopsies^{1, 2}. In presence of pulmonary tuberculosis incidence increases to 0.3% to 2.3% of autopsies³. The reason for its relative rarity is attributed to bactericidal property of gastric acid, scarcity of lymphoid tissue in gastric wall and intact gastric mucosa of the stomach⁴. None of our patients had pulmonary tuberculosis or tuberculosis elsewhere.

The antrum and prepyloric regions are the most common sites of tuberculous lesions in the stomach, and the duodenum is occasionally involved^{5, 6}. The possible routes of infection include direct infection of the mucosa, hematogenous spread or extension from neighboring tuberculous lesion. The numerous lymph follicles in the pyloric region, and the superimposition of tuberculosis on a non-specific ulcer, which is common in the region, have been cited as reasons for the higher incidence of tuberculosis in the pyloric region^{7, 8}. However, there are few reports about an ulcer or mass being caused by *Mycobacterium tuberculosis* close to gastroesophageal junction^{4, 9}. In our

patient's duodenum was involved in two cases and pylorus in one.

The clinical presentation of gastroduodenal tuberculosis is entirely nonspecific with complaints of epigastric pain, vomiting, and weight loss^{3, 5} predominating. Hematemesis^{3, 6, 9}, perforations^{7, 8}, gastric outlet obstructions², surgical obstructive jaundice have all been reported. The cause of obstruction can be either stricture or external compression with reported incidence of 59% and 41% respectively¹⁰. All of our patients presented with features of upper gastrointestinal tract obstruction and had stricture as the cause of obstruction.

Endoscopic brush cytology and biopsy is only occasionally successful in diagnosis³. Submucosal location of the lesion has been cited as a reason for failure of endoscopic biopsies^{9, 11}. The success rate of gastric brush cytology in diagnosing Gastroduodenal tuberculosis has been reported in 7 of 120 patients with gastric symptoms¹². Only one of our patients had diagnosis suggested by endoscopy.

ATT is effective for treating patients diagnosed by endoscopic biopsy or brush cytology, who do not have complications^{3, 9, 12}. Due to lack of accurate clinical diagnosis and sensitive laboratory investigations, most patients need surgical intervention for diagnosis. Patients presenting with diagnostic dilemma or with complications such as a pyloric mass, stenosis, bleeding, or perforation require surgery. Perioperative biopsy², under running a bleeder in ulcer base¹³, truncal vagotomy with gastrojejunostomy^{5, 6} and partial or subtotal gastrectomy^{5, 11} may be required, depending on the operative findings. A full course of ATT should always complement any operation for Gastroduodenal tuberculosis.

In conclusion, Gastro-duodenal tuberculosis is seldom diagnosed pre-operatively. High index of suspicion is required in young patients residing in endemic areas, patients with short duration of symptoms, early onset of gastric outlet obstructions and non responders to anti ulcer therapy. Cytological and histopathological evidence of caseating granuloma, epithelioid cells, or acid-fast bacilli or a combination of these three features is the key for determining the diagnosis.

BIBLIOGRAPHY.

1. Tromba JL, Inglese R, Reiders B, Todaro R. Primary gastric tuberculosis presenting as pyloric outlet obstruction. *Am J Gastroenterology* 1991; 86: 1820-2.
2. Woudstra M, van Tilburg AJ, Tjen JS. Two young Somalians with gastric outlet obstruction

- as a first manifestation of gastroduodenal tuberculosis. *Eur J Gastroenterol Hepatol* 1997; 9: 393-6.
3. Sharma BL, Prasad H, Bhasin DK, Singh K. Gastroduodenal Tuberculosis presenting with massive hematemesis in a pregnant woman. *J Clin Gastroenterol* 2000; 30: 336.
 4. Lin OS, Wu SS, Yeh KT, Soon MS. Isolated gastric tuberculosis of the cardia. *J Gastroenterol Hepatol* 1999; 14: 258-61.
 5. Subei I, Attar B, Schmitt G, Levendoglu H. Primary gastric tuberculosis: a case report and review of literature. *Am J Gastroenterol* 1987; 82: 769-72.
 6. Loig JD, Vaiphei K, Tashi M, Kochhar R. Isolated gastric tuberculosis presenting as massive hematemesis: Report of a case. *Surgery Today* 2000; 30: 921-2.
 7. Palmer ED. Tuberculosis of the stomach and the stomach in tuberculosis. *Am Rev Tuberc* 1950; 61: 116-30.
 8. Clagett OT, Walters W. Tuberculosis of the stomach. *Arch Surg* 1938; 37: 505-20.
 9. Salpeter SR, Shapiro RM, Gasman JD. Gastric tuberculosis presenting as fever of unknown origin. *West J Med* 1991; 155: 412-3
 10. Negi SS, Sachdev AK, Chaudhary A, Kumar N, Gondal R. Negi. Surgical management of obstructive gastroduodenal tuberculosis. *Trop Gastroenterol* 2003; 24: 39-41.
 11. Kuganeswaran E, Smith OJ, Quiason SG, Clarkston WK, Pandya PK, DePond W. Both massive upper and lower gastrointestinal haemorrhage secondary to tuberculosis. *Am J Gastroenterol* 1998; 94: 271-2.
 12. Jain S, Kumar N, Jain SK. Gastric tuberculosis endoscopic cytology as a diagnostic tool. *Acta Cytol* 2000; 44: 987-92.
 13. Weissman D, Gumasti VV, Dave PB, William K. Bleeding from a tuberculous gastric ulcer. *Am J Gastroenterol* 1990; 85: 742-44.